

Dissection de l'Ecrevisse

**Aline Muyle
2012**

Male

**Orifice génital
mâle (P5)**

**Stylets
(PI1 et PI2)**



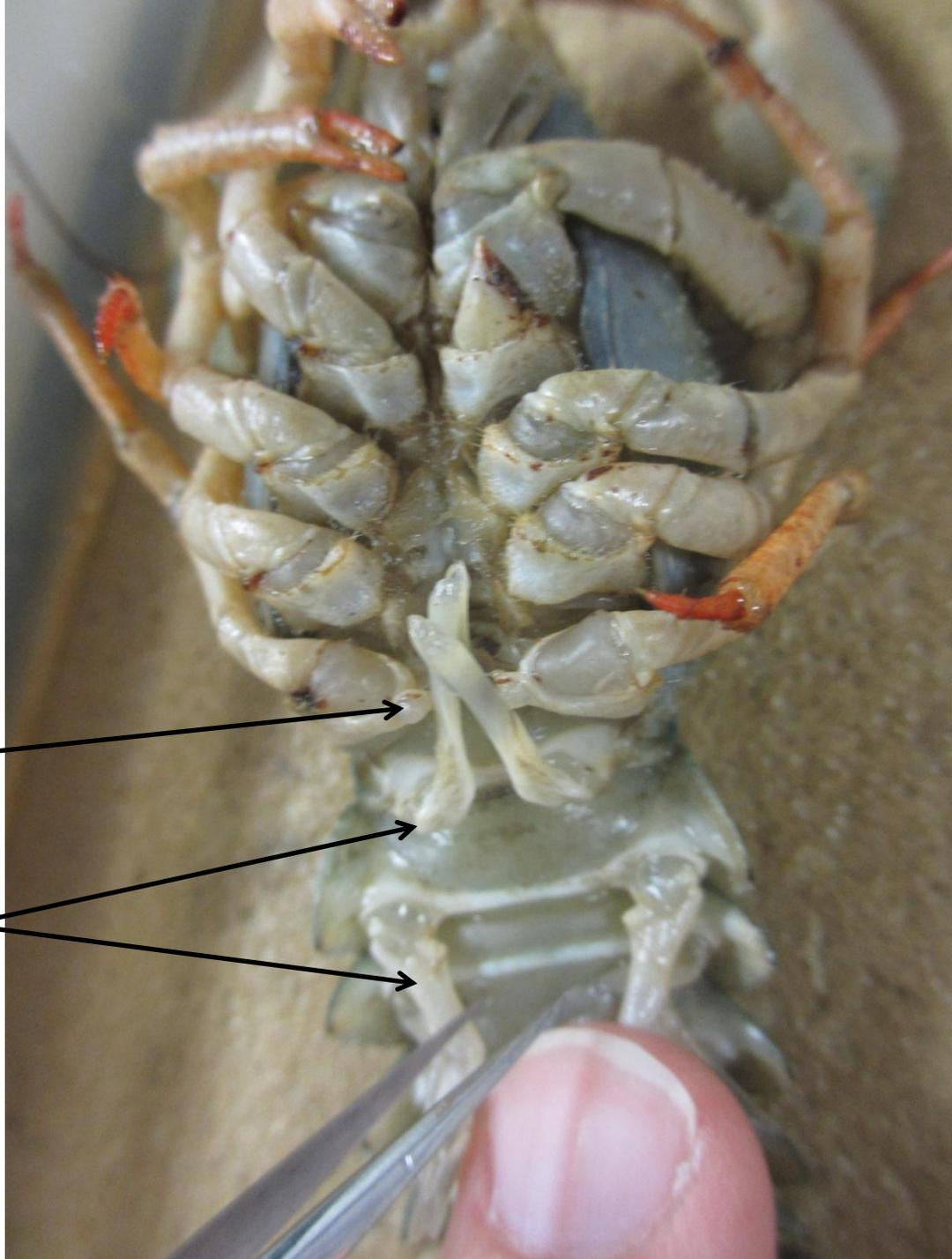

Femelle



Péréiopode 1

Péréiopode 2

Péréiopode 3

Péréiopode 4

Péréiopode 5

Pléopode 1

Pléopode 2

Pléopode 3

Pléopode 4

Pléopode 5

**Orifice génital
femelle (P3)**

P1 atrophié

céphalothorax

Antennes (coupées)

Antennules

oeil

rostre

Région hépathique

Région gastrique

Région cardiaque

Région branchiale

abdomen

Péréiopode 1

Uropode

Telson





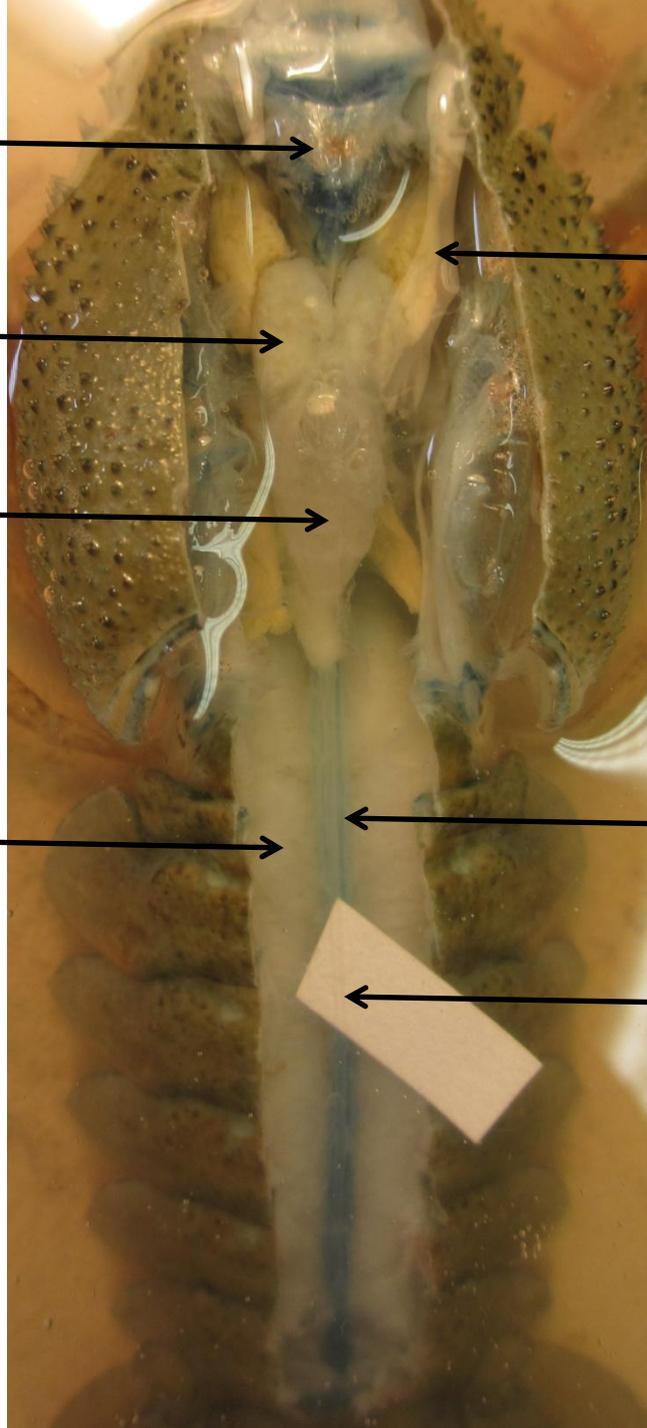

estomac →

← **hépatopancréas**

ovaire →

coeur →

Musculature abdominale →

← **Intestin (bleu)**

← **Aorte (translucide)**

Femelle

estomac



hépatopancréas



ovaire



oviducte

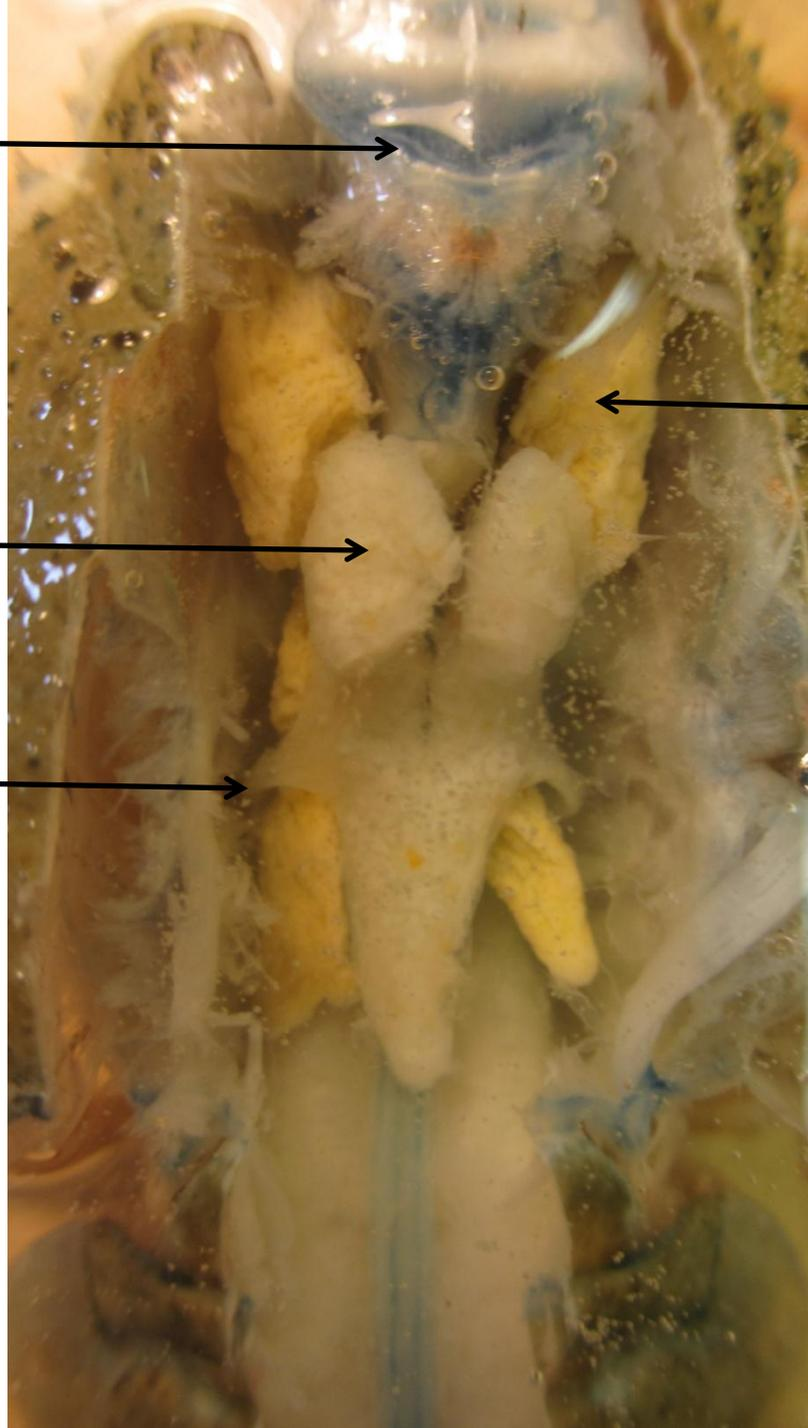

Mâle

estomac



hépatopancréas



Canal déférent



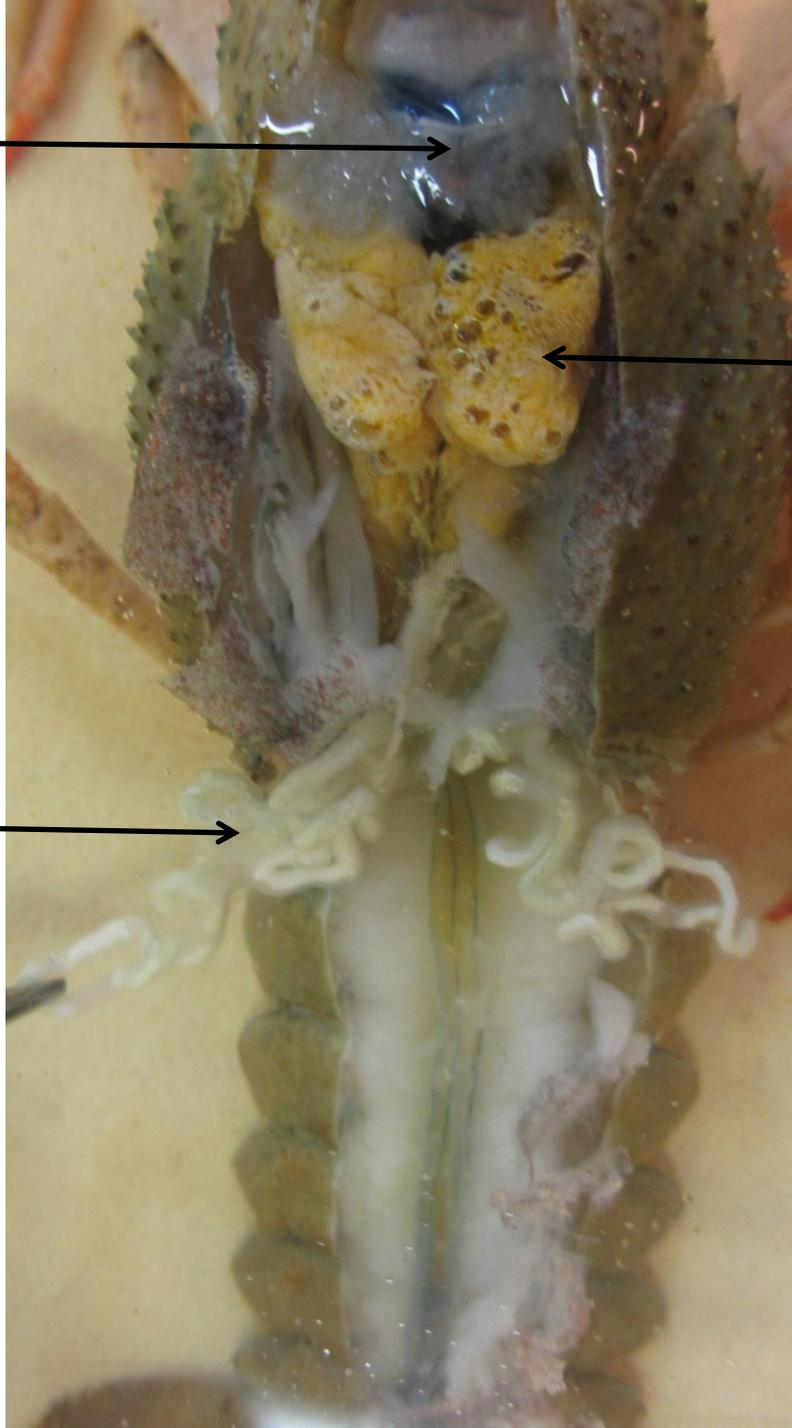

estomac



hépatopancréas



intestin

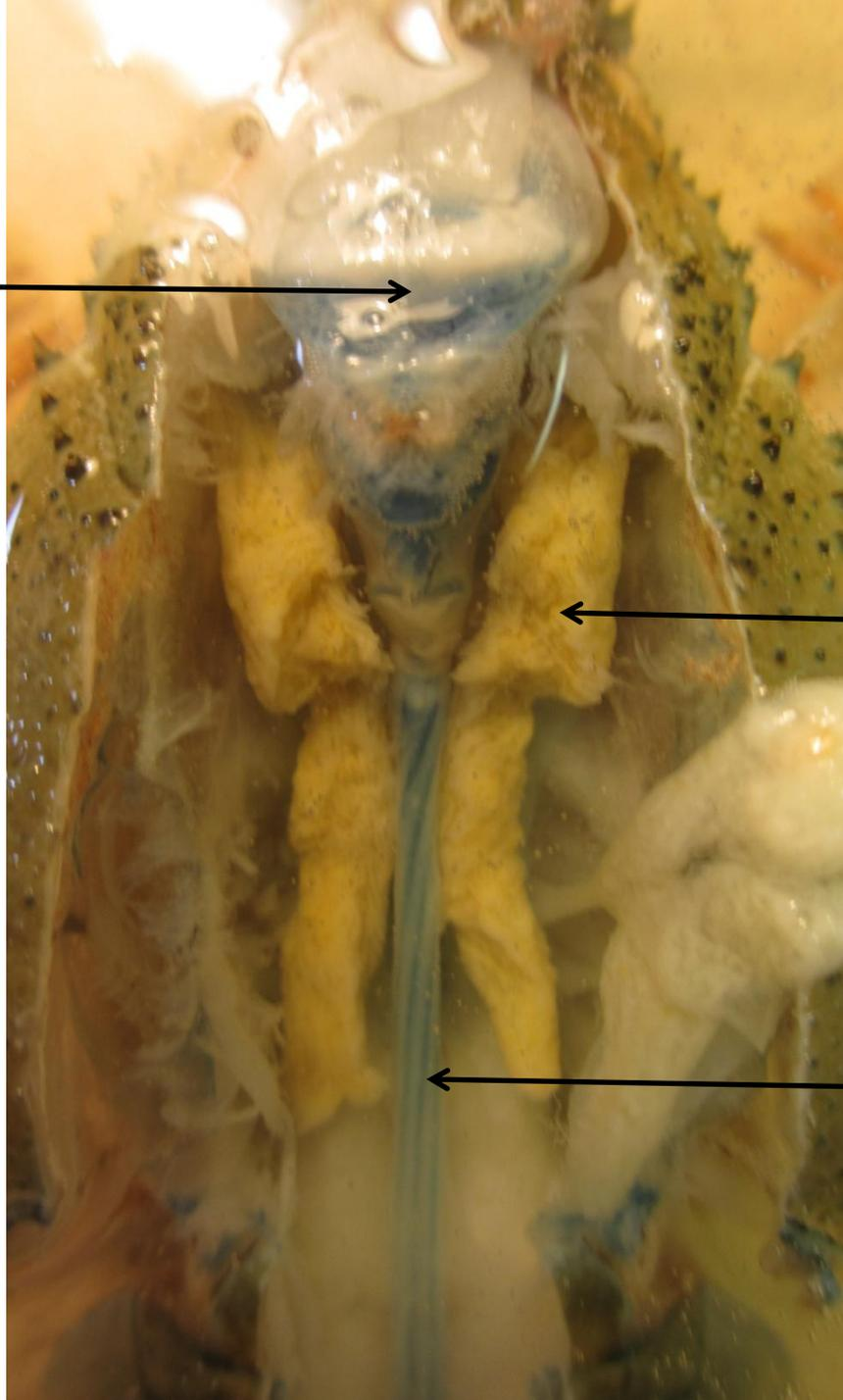

Moulinet gastrique ouverture ventrale

Dent latérale

Dent médiane

hépatopancréas



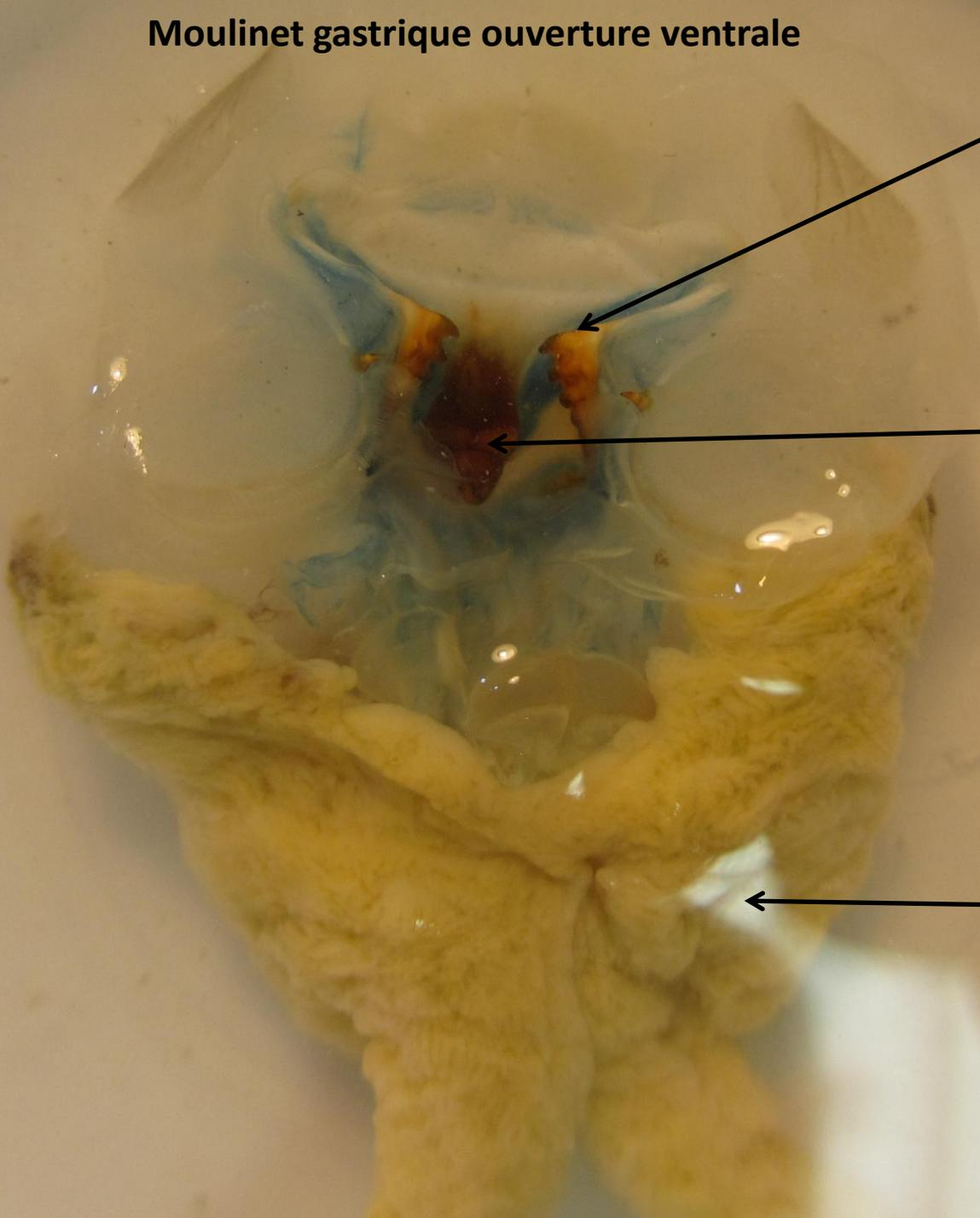

**Chaine nerveuse
ventrale**





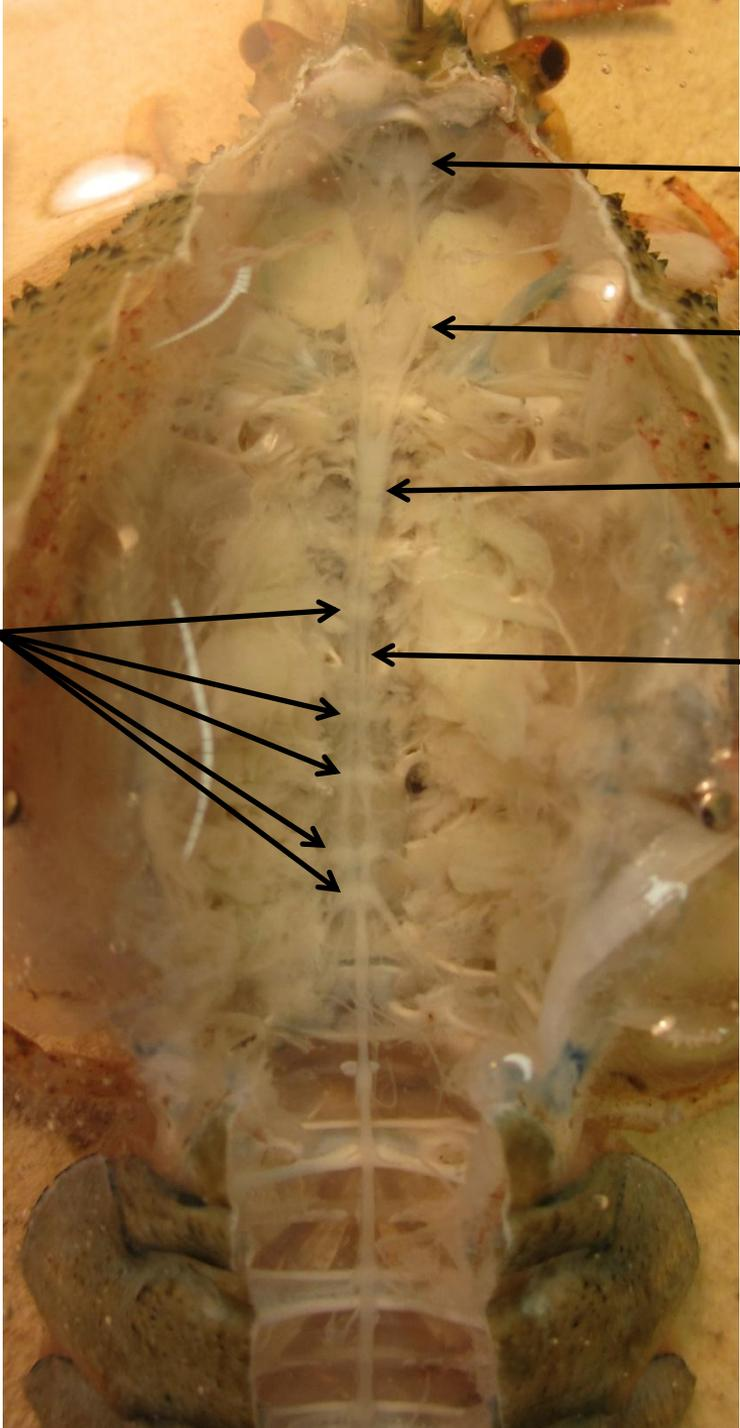

**Ganglions
cérébroïdes**

**Collier
péριοesophagien**

**Ganglion
infraesophagien**

2 connectifs accolés

**5 paires de ganglions
thoraciques**



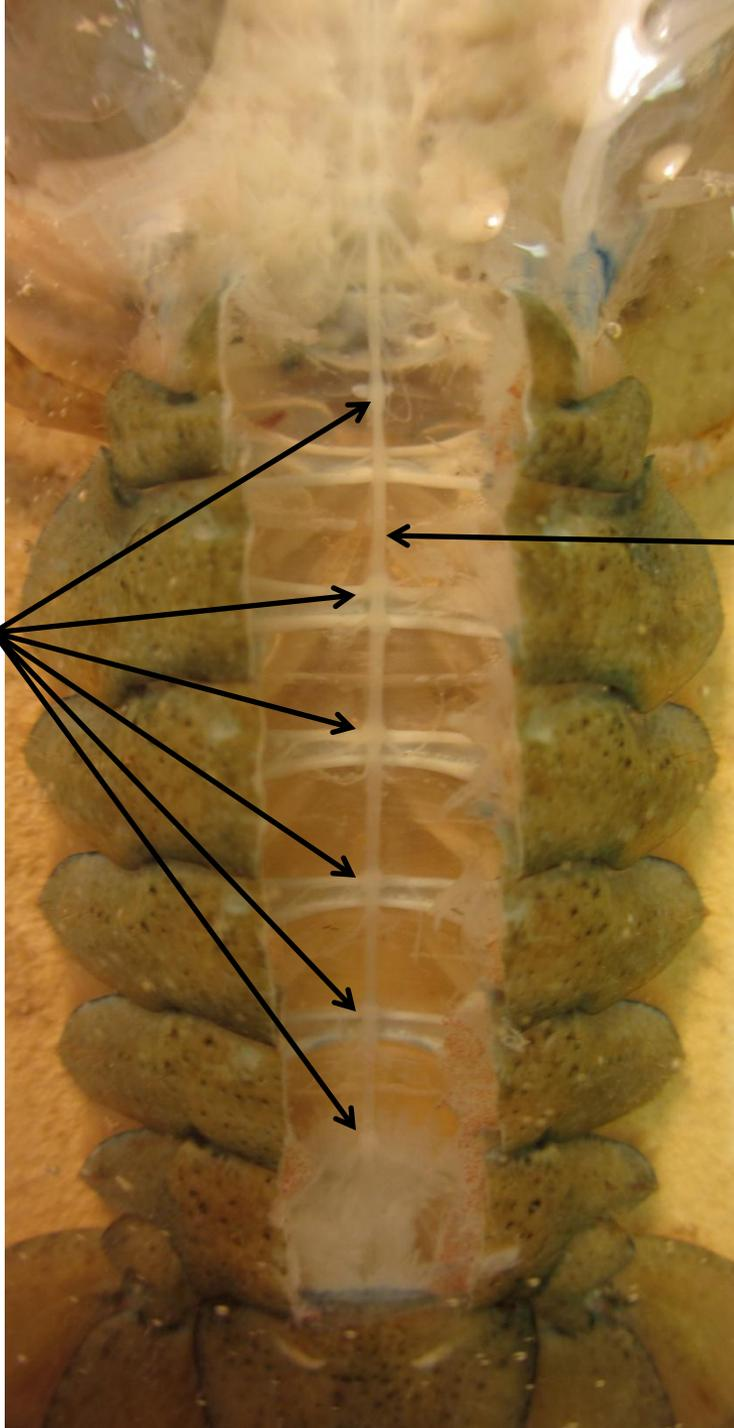

**6 paires de ganglions
abdominaux**

2 connectifs accolés



Antennule

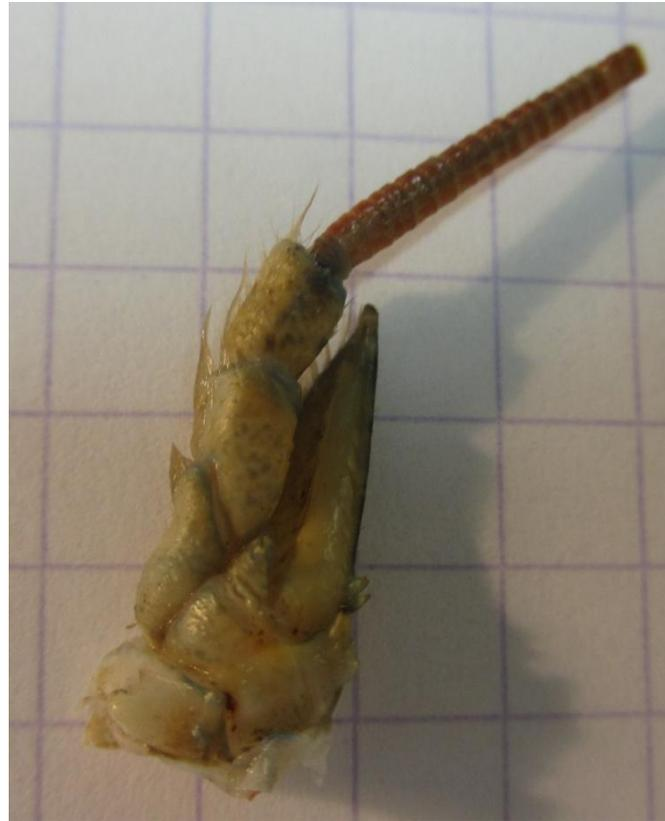

Antenne

Mandibule



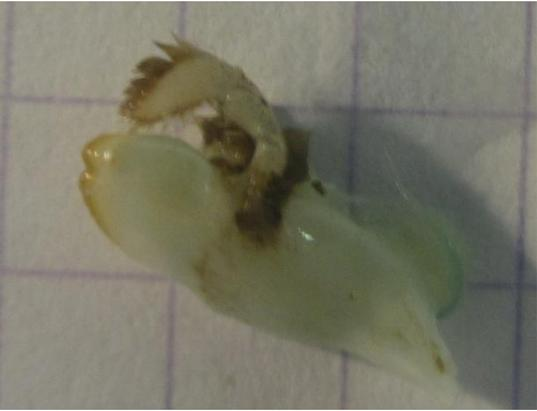

Maxillule



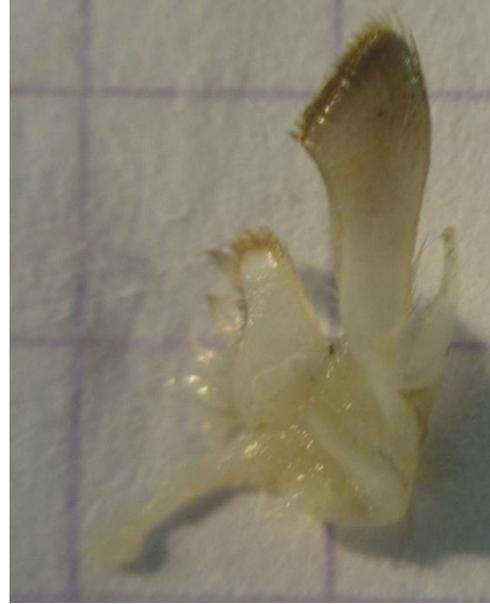

Maxille



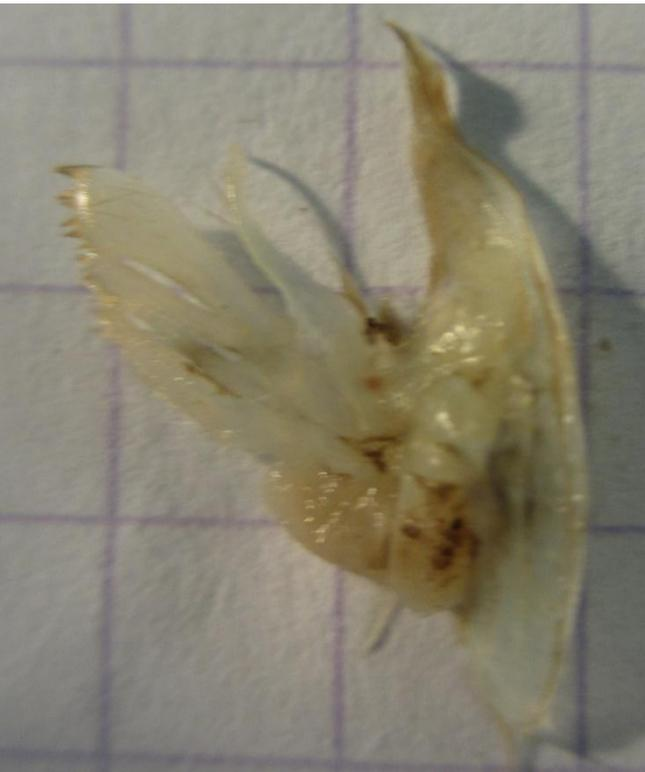

Maxillipède 1





Maxillipède 2



Maxillipède 3



Péréiopode 1

Péréiopode 2

Péréiopode 3

Péréiopode 4

Péréiopode 5



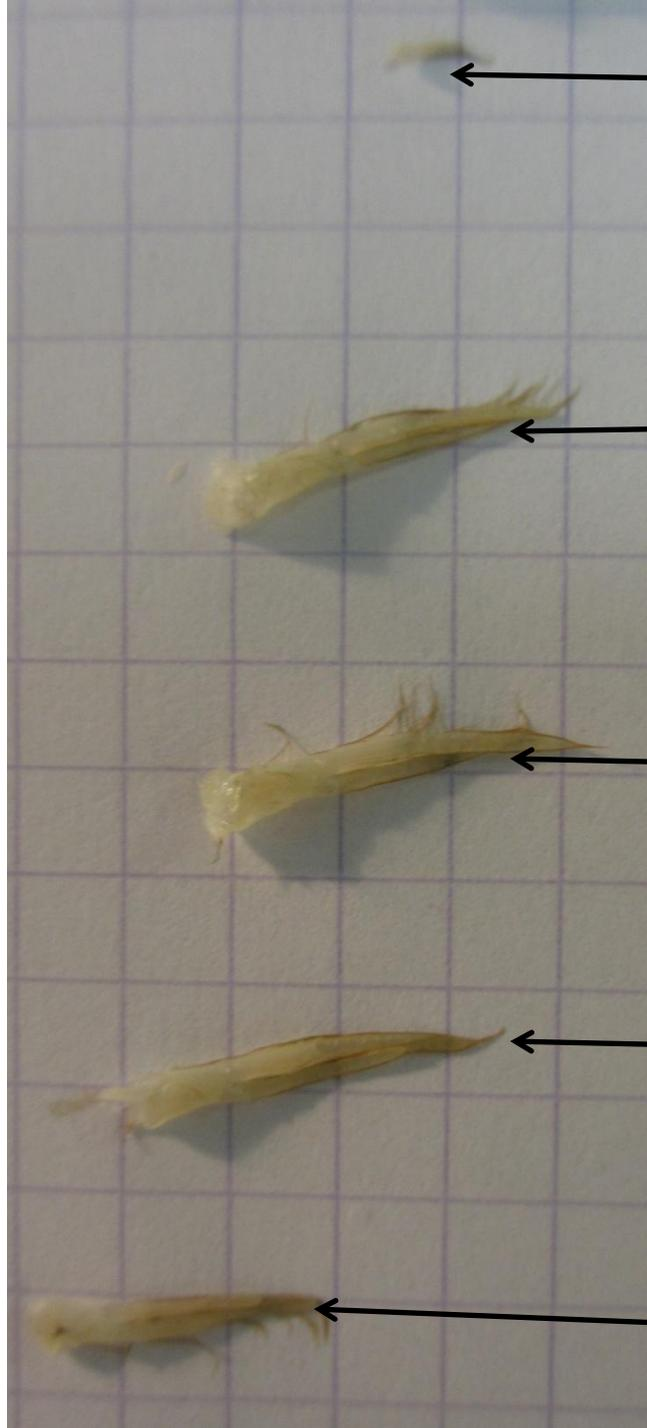

Pléopode 1

Pléopode 2

Pléopode 3

Pléopode 4

Pléopode 5