Dissection du Gardon

**Aline Muyle
2012**

Bouche

Oeil

Opercule

Ouïe



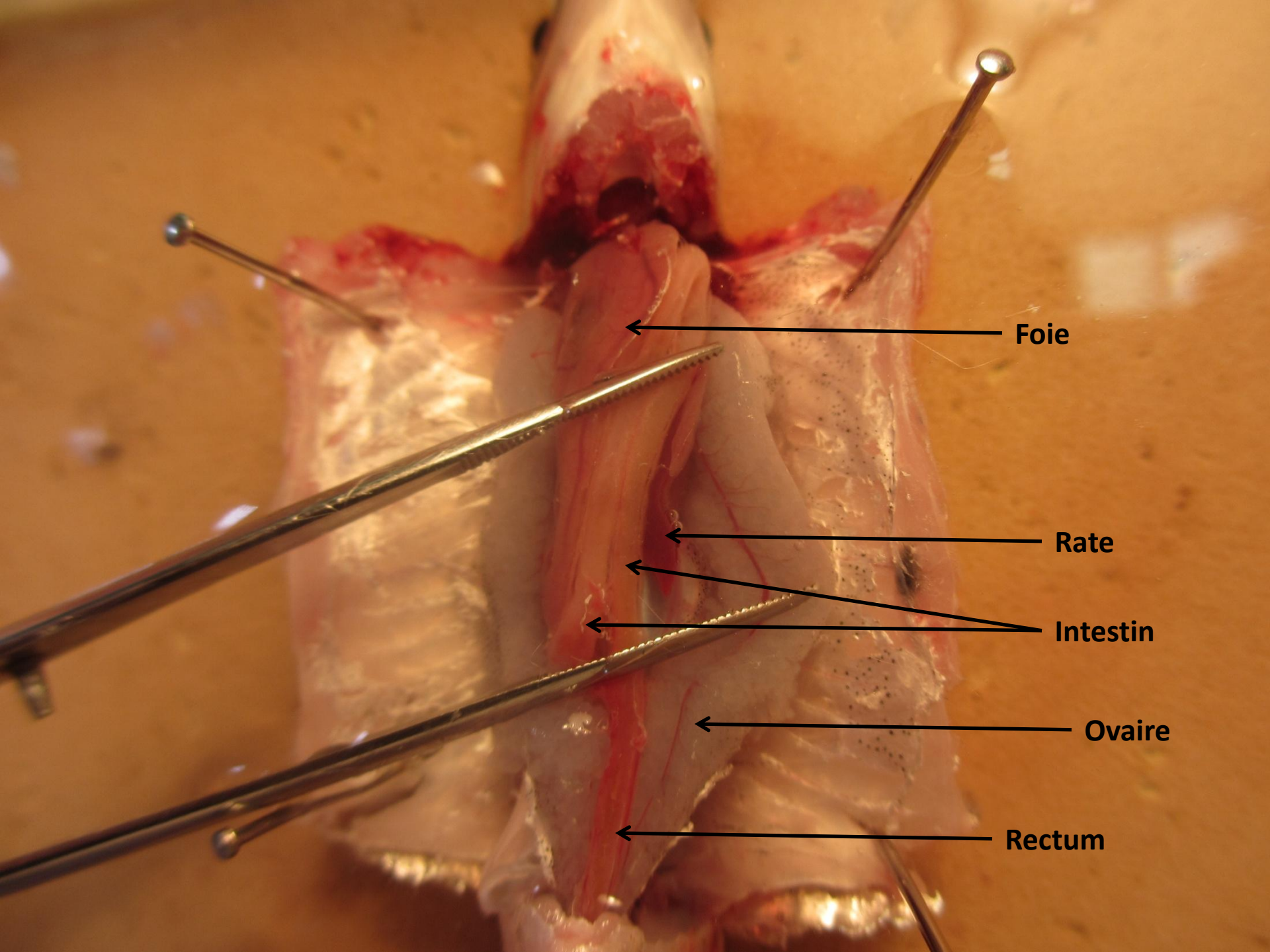

Foie

Rate

Intestin

Ovaire

Rectum

**Vésicule
biliaire**

foie

Intestin





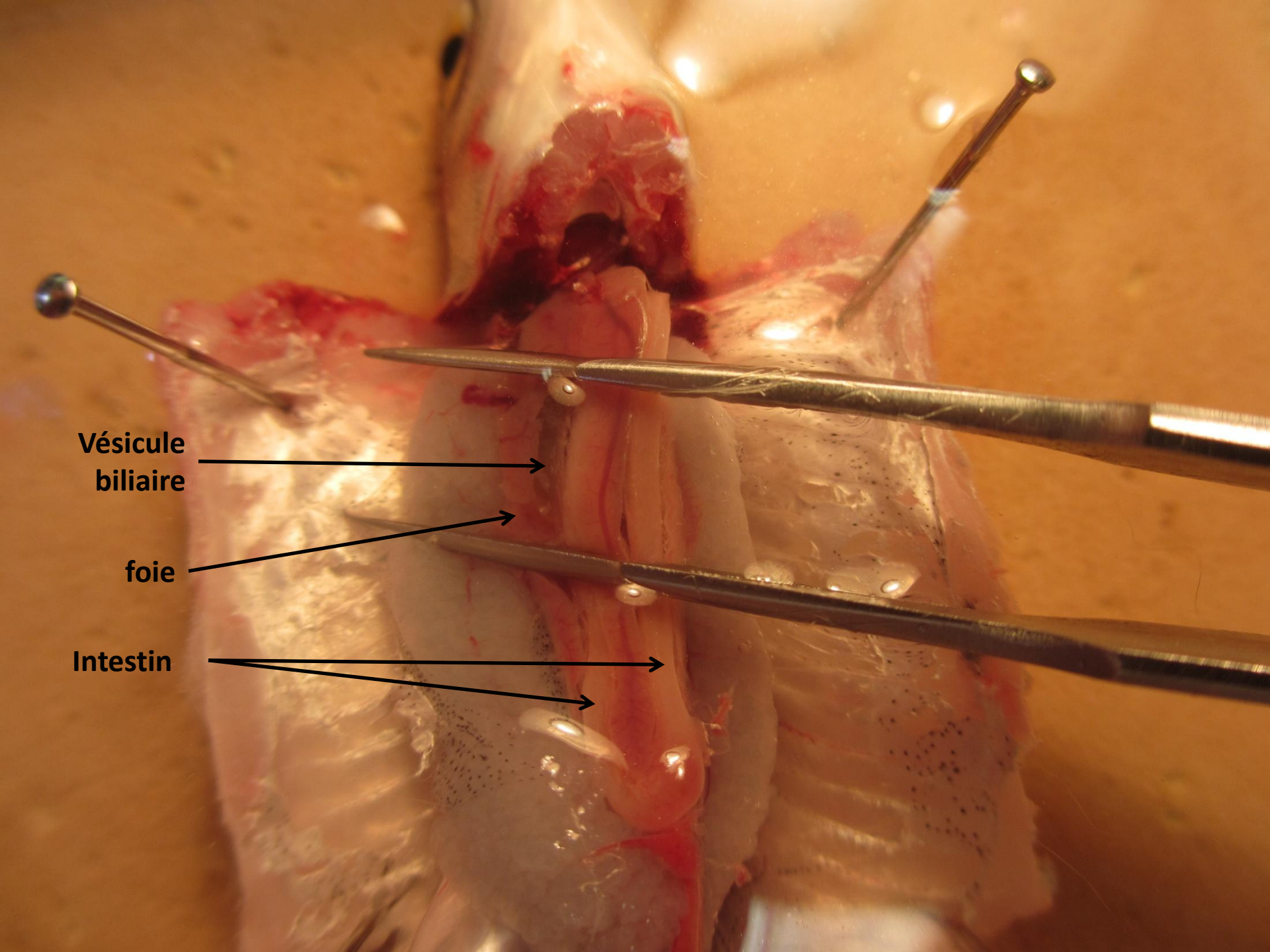

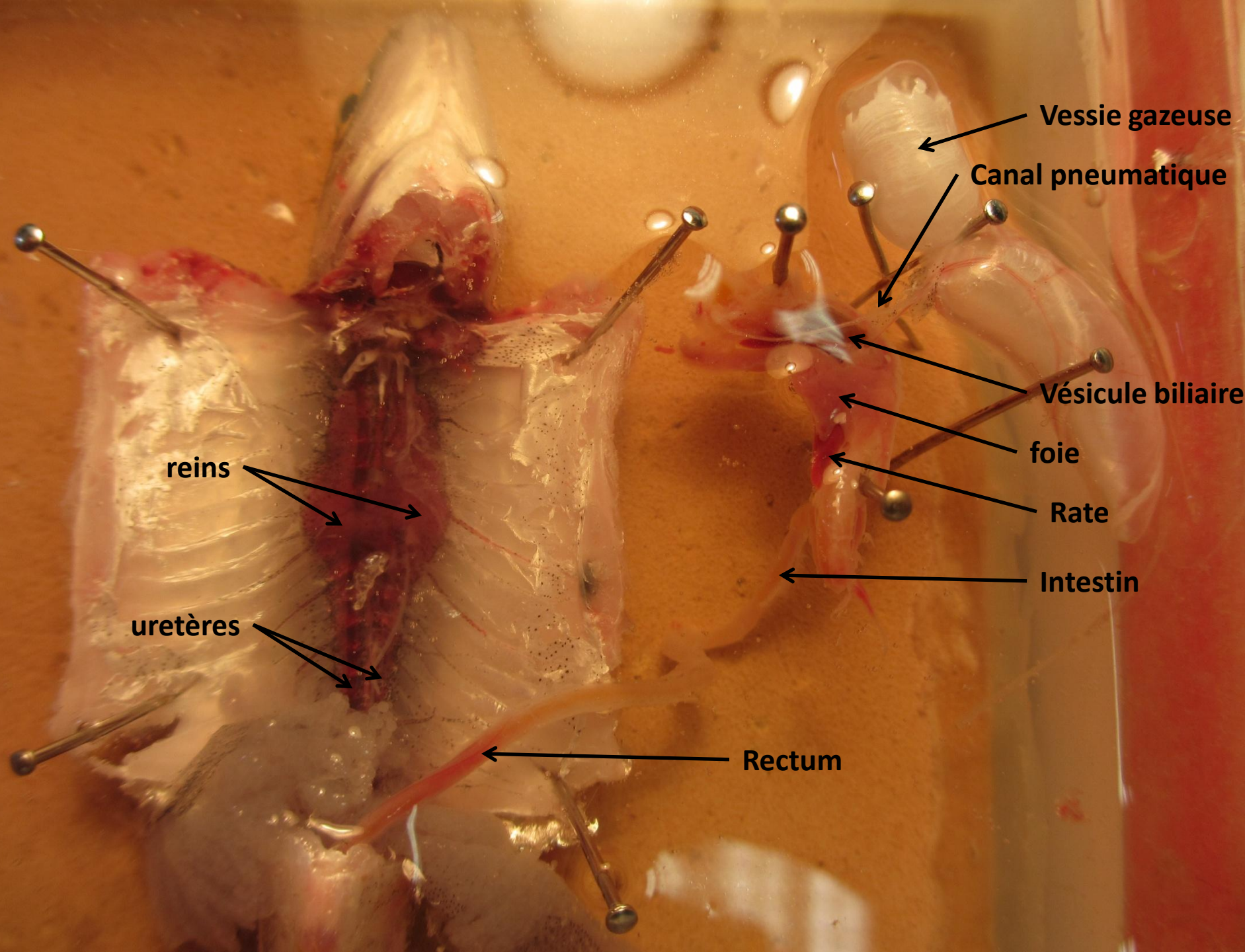

Vessie gazeuse

Canal pneumatique

Vésicule biliaire

foie

Rate

Intestin

Rectum

reins

uretères



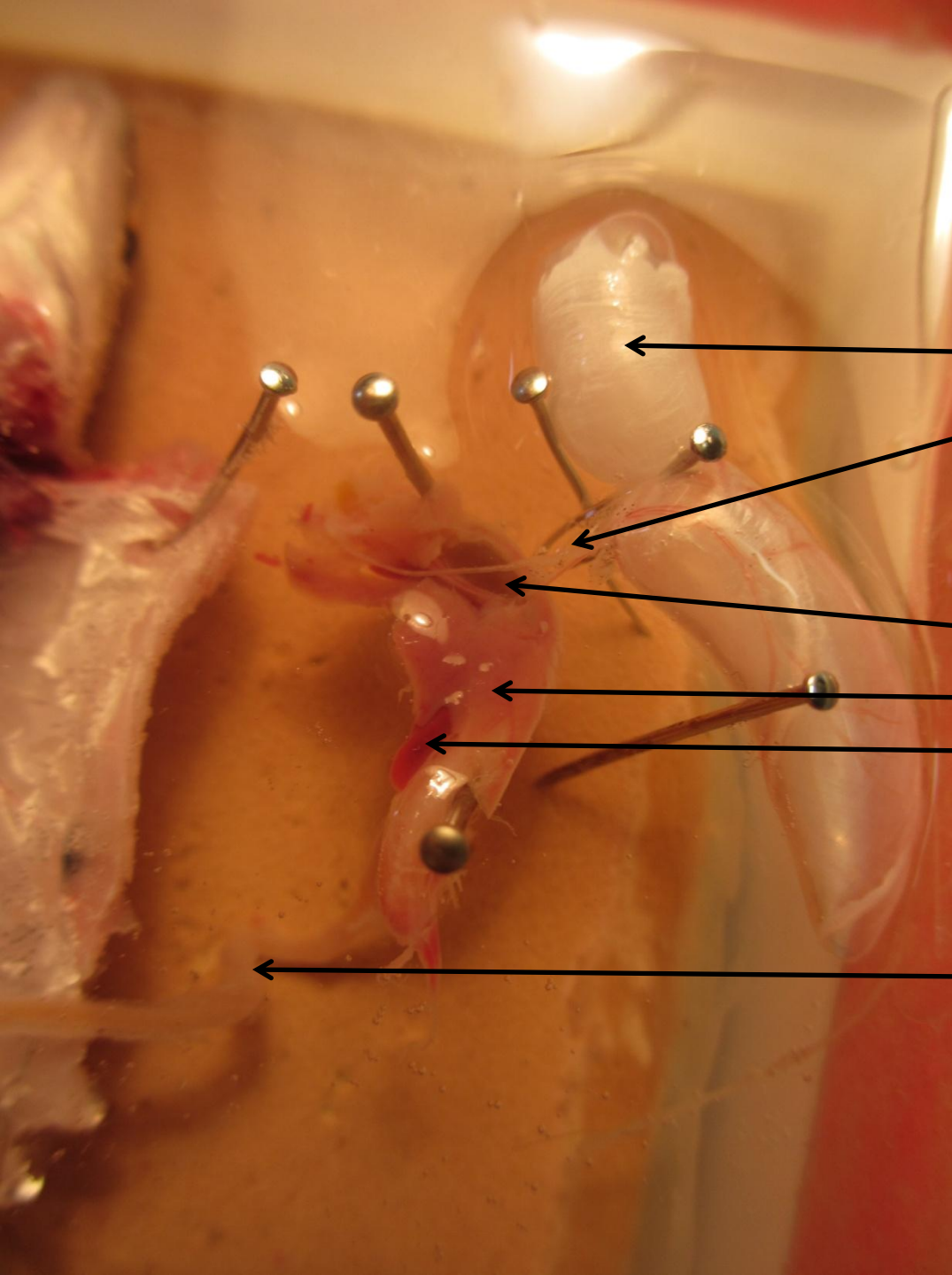

Vessie gazeuse

Canal pneumatique

Vésicule biliaire

foie

Rate

Intestin



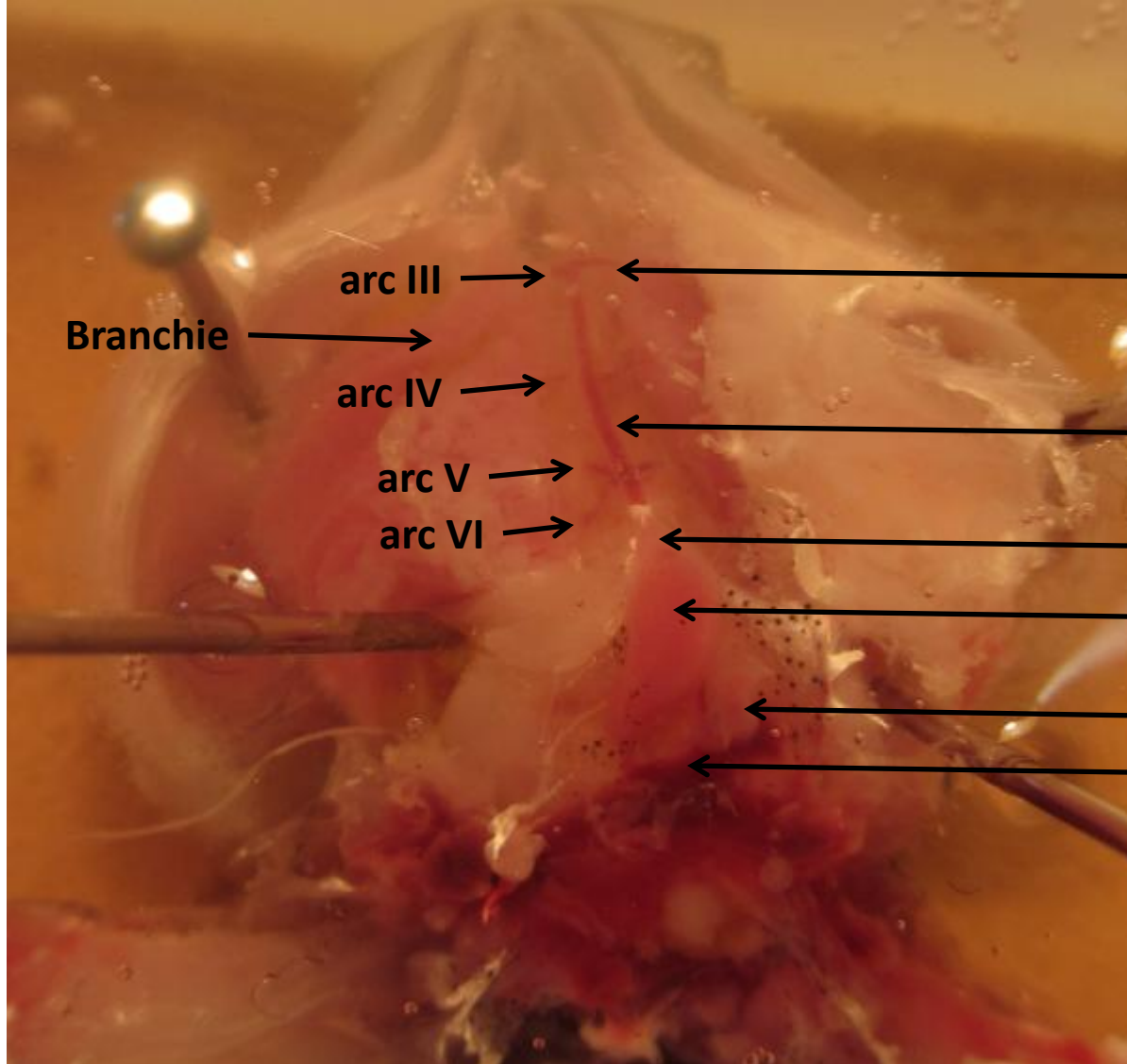

Branchie

arc III

arc IV

arc V

arc VI

**Artère branchiale
= arc aortique**

Aorte ventrale

Bulbe artériel

Ventricule

Oreillette

Sinus veineux



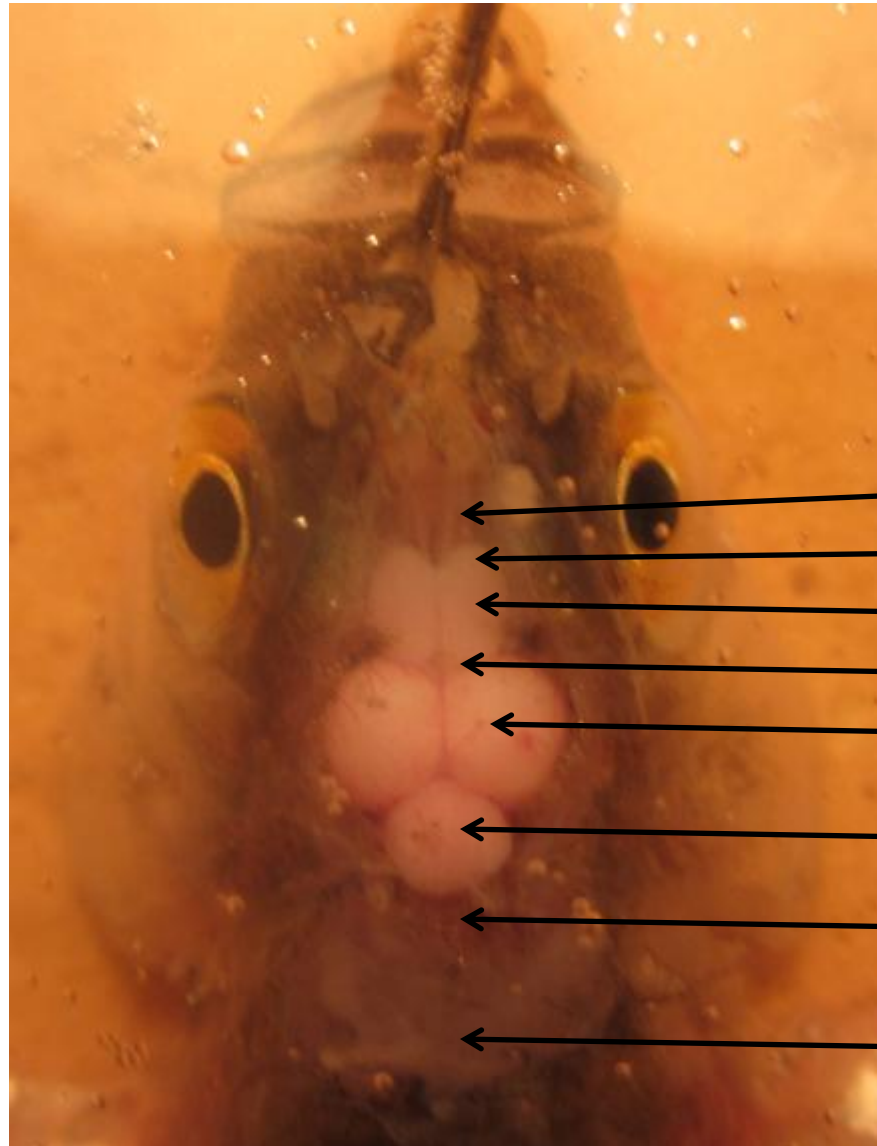

Nerf olfactif

Lobe olfactif

Hémisphère cérébral

Epiphyse

Lobe optique

Cervelet

(Bulbe rachidien)

(Moelle épinière)